# Key diagram: 3

04.003



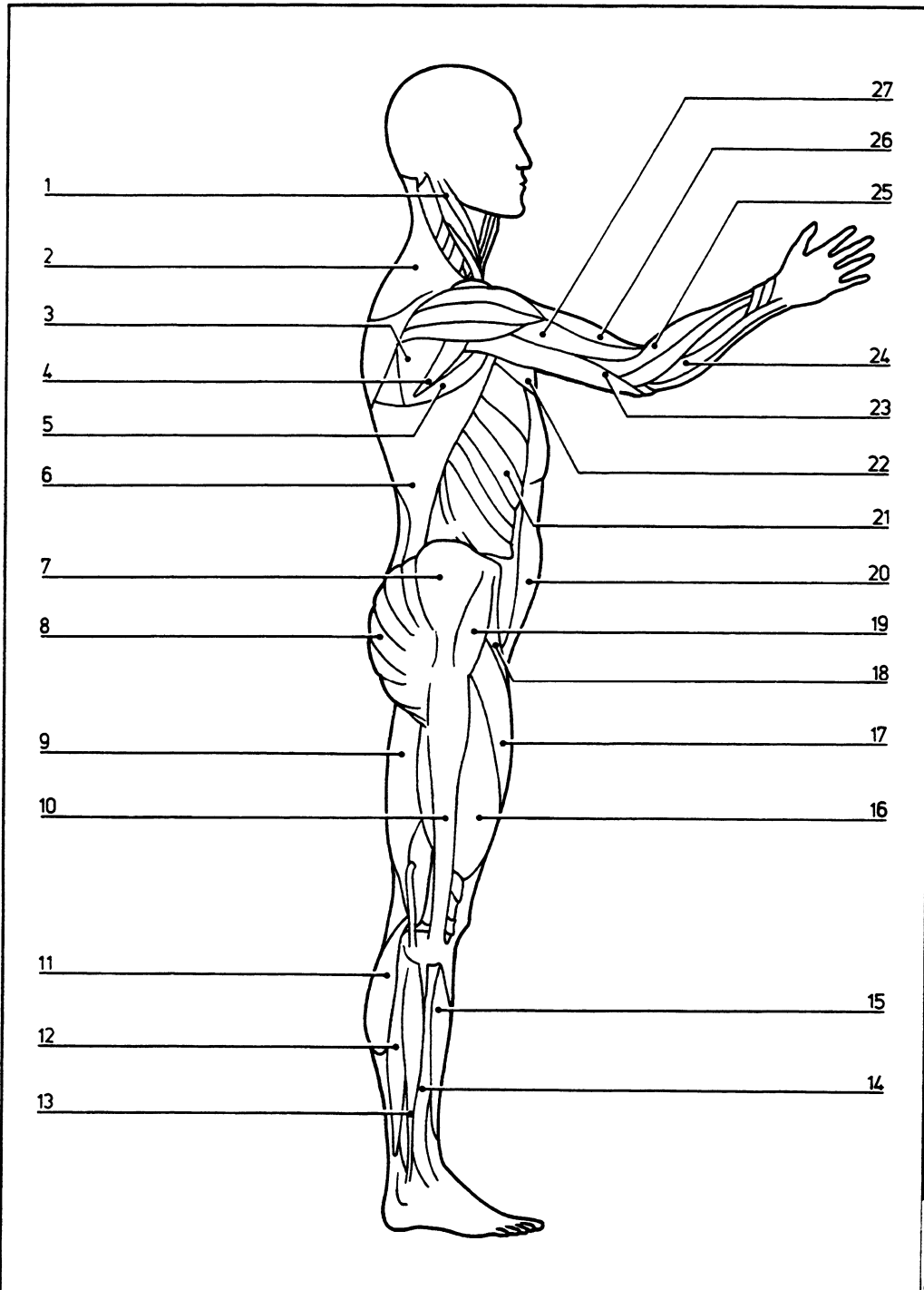

© DIAGRAM

**Lateral view of superficial muscles**

- |                              |                                     |                                      |
|------------------------------|-------------------------------------|--------------------------------------|
| <b>1</b> Sternocleidomastoid | <b>9</b> Biceps femoris             | <b>19</b> Tensor fasciae latae       |
| <b>2</b> Trapezius           | <b>10</b> Fascia lata               | <b>20</b> Rectus abdominis           |
| <b>3</b> Infraspinatus       | <b>11</b> Gastrocnemius             | <b>21</b> External abdominal oblique |
| <b>4</b> Teres minor         | <b>12</b> Soleus                    | <b>22</b> Pectoralis major           |
| <b>5</b> Teres major         | <b>13</b> Peroneus longus           | <b>23</b> Triceps brachii            |
| <b>6</b> Lattissimus dorsi   | <b>14</b> Extensor digitorum longus | <b>24</b> Extensor carpi ulnaris     |
| <b>7</b> Gluteus medius      | <b>15</b> Tibialis anterior         | <b>25</b> Brachioradialis            |
| <b>8</b> Gluteus maximus     | <b>16</b> Vastus lateralis          | <b>26</b> Biceps brachii             |
|                              | <b>17</b> Rectus femoris            | <b>27</b> Brachialis                 |
|                              | <b>18</b> Sartorius                 |                                      |